

Available Online at http://www.recentscientific.com

International Journal of Recent Scientific Research Vol. 7, Issue, 12, pp. 14858-14860, December, 2016 International Journal of Recent Scientific Research

# **Case Report**

# PRIMARY NON HODGKINS LYMPHOMA OF LIVER AND PANCREAS IN AN AIDS PATIENT: A CASE REPORT

# Jhutan Chowdhury and K Romeo Singh

Department of Medicine, Regional Institute of Medical Sciences, Imphal West, Pin-795004, Manipur, India

#### ARTICLE INFO

### ABSTRACT

Article History: Received 18<sup>th</sup> September, 2016 Received in revised form 10<sup>th</sup> October, 2016 Accepted 06<sup>th</sup> November, 2016 Published online 28<sup>th</sup> December, 2016

#### Key Words:

HIV, primary NHL, liver & pancreas, rarity

Lymphoid malignancies are defining manifestations in HIV infection (usually stage 3 - AIDS). The risk of lymphoma in HIV patients is 0.8% per year. Here we report a case of a diagnosed HIV patient on ART (Tenofovir, Lamivudine, Efavirenz), presented with upper right quadrant pain abdomen, jaundice and generalised weakness for 1 month. He had SOLs in liver and pancreas and on FNAC and histopathology of SOL showing features of non-hodgkins lymphoma (NHL) which was positive for CD20.

**Copyright** © **Jhutan Chowdhury and K Romeo Singh., 2016**, this is an open-access article distributed under the terms of the Creative Commons Attribution License, which permits unrestricted use, distribution and reproduction in any medium, provided the original work is properly cited.

### **INTRODUCTION**

Primary extranodal non-Hodgkin's lymphomas (NHL) arise from tissue other than lymph nodes and even from sites which normally contain no lymphoid tissue. At least one-fourth of the lymphomas are probably of extranodal origin. Gastrointestinal tract is the most common site of extra nodal non-Hodgkin's lymphomas (NHLs), accounting for 15-20% of all NHL cases. Stomach is the most common site of extranodal gastrointestinal lymphoma.<sup>1</sup> Although secondary involvement of the pancreas is seen often in cases of gastrointestinal lymphoma but primary pancreatic lymphoma (PPL) is an extremely rare disease that can mimic pancreatic carcinoma. Fewer than 2% of extra-nodal malignant lymphomas and 0.5% of all pancreatic masses constitute PPL.<sup>2</sup> The incidence is expected to be higher in patients of human immunodeficiency virus (HIV) but occurrence of PPL in acquired immune deficiency syndrome (AIDS) is limited to case reports.

Primary liver lymphoma is also rare, corresponding to less than 1% of all lymphomas<sup>3</sup>, 0.4% of extranodal NHL<sup>4</sup> and approximately 0.01% to 0.06% of the non-Hodgkin lymphomas.<sup>5</sup>

### Case Report

A 46 year old male patient presented with complains of generalized weakness and right upper abdominal pain for 1 month of duration. The patient was grossly emaciated with

jaundice and right hypochondrial tenderness. No other abnormalities were detected by clinical examination.

Routine laboratory investigation showing mild anaemia, raised ESR, raised bilirubin, liver enzymes (ALT/AST) and ALP and markedly raised LDH (strongly pointing towards malignancy). The patient was seropositive for HIV 1 antibodies with CD4 count of 120 and was started on antiretroviral therapy with tenofovir, lamivudie and efavirenz. Patient was tested negative for hepatitis –B surface antigen (HBSAg), hepatitis- C antibody (HCVAb) and Epstein-Barr Virus (EBV) antibody. Alpha feto protein, CEA, CA 19-9 levels were within normal range. CECT abdomen showed hepatomegaly with multiple hypodense lesions with largest one of 2.3cm in diameter and pancreatic head shows ill defined hypodense lesion of 1.7x1.8cm without any lymph node enlargement. MRI abdomen revealed multifocal nodular lesion in liver with bulky head of pancreas with cystic lesion which suspect HCC.

However on FNAC from SOL of liver and pancreas showed immature lymphoid cells in the background of few mature lymphocytes and lymhoglandular bodies, suggestive of hemato lymphoid malignancy. A CT guided biopsy showed high grade lymphoid cells on histopathological examination (HPE). On immunohistochemical (IHC) staining cells were positive for CD20 (B cell marker), CD45 (leucocyte common antigen), negative for CD3 (T cell marker). Hence the diagnosis of primary NHL involving liver and pancreas was made.

Department of medicine, Regional Institute of Medical Sciences, Imphal West, Pin-795004, Manipur, India

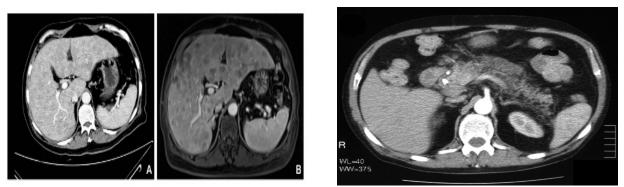

Fig.1A

Fig.1B

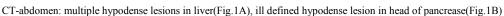

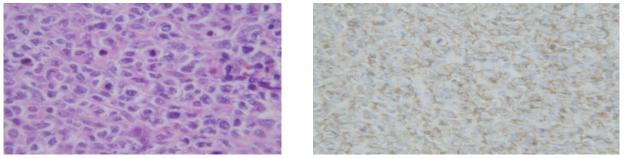

Fig.2A

Fig.2B

HPE- immature lymphoid cells in the background of few mature lymphocytes and lymhoglandular bodies(fig.2A) and immunohistochemical staining showing positive for CD20(fig.2B)

# DISCUSSION

Malignancy of lympnoid cells arise from cells of immune system at different stage of differentiation. Some of them present as leukemia and others as lymphomas. Non-Hodgkin lymphomas (NHL) were separated from Hogdkin lymphoma by recognition of Sternberg-Reed cells early in th 20<sup>th</sup> century.

NHLs are more frequent in the elderly with male predominance. Lymphomas are occur in increased frequency in patients with AIDS, usually with CD4+ T cell< 200/micro l. At least 4% of all AIDS patients develop lymphoma during the course of illness.<sup>6</sup>

NHL is a rare cause of pancreatic masses. Freeman *et al.* reported that only 0.6% of extranodal malignant lymphoma coming from the pancreas.<sup>7</sup> Primary hepatic lymphoma commonly presents at fifth decade with male predominance. The most common presenting symptom is abdominal pain with hepatomegaly and jaundice is occasional physical findings. There is high prevalence of HCV or HBV infection in PLL patients. 40% - 60% of PHL seen in HCV infected patients.<sup>8</sup> Our patient, 46years old male presented with right upper abdominal pain with generalized weakness. Patient was having jaundice and right hypochondrial tendernes. He was found to be HIV seropositive with CD4+ T cell count 120/micro l, but he was negative for both HbsAg and HCV Ab.

Though tumor can involve any part of pancrease, head of the pancreas is the most common site of PPL (>80%).<sup>9</sup> Primary liver lymphoma may present as single or multiple masses or even as a diffuse infiltration.

In our case there is multiple hypodense lesions with largest one of 2.3cm in liver and an ill defined hypodense lesion of 1.7x1.8 cm in the head of pancreas.

Lactate dehydrogenase level can be elevated in in NHL as well as adenocarcinoma. The serum CA19-9 level in patients with PPL is usually normal.<sup>10</sup> In our case, the elevated LDH level (425 IU/L), and normal CA19-9 levels ruled out pancreatic adenocarcinoma. CT-guided FNAC from SOL of liver and pancreas also showed immature lymphoid cells and lymhoglandular bodies which suggest hemato lymphoid malignancy and was confirmed by immunohistochemical staining for CD20 (B cell marker), CD45 (leucocyte common antigen).

### CONCLUSION

PPL is a rare neoplasm that mimics pancreatic adenocarcinoma but treatment and prognosis is totally different. PHL is also again extremely rare disease, usually related to HBV or HCV infection but can occur in immunocompromised patient (AIDS). Patient may present with non-specific clinical feature. But with strong suspicion especially in immunocompromised patient if invasive investigation done we can reach to proper diagnosis and also increase the survival of patient as the disease is treatable and with new drugs such as rituximab.

### References

- 1. Freeman C, Berg JW, Cutler SJ. Occurrence and prognosis of extranodal lymphomas. Cancer 1972; 29: 253-60.
- 2. Ettahri H, Elkabous M, Laanaz S, Layachi M, Laamarti L, Elghissassi I and Errihani H. Primary pancreatic

lymphoma, a case report and review of literature. *Austin journal of medical oncology*; September 10, 2015.

- Emile, J.F., Azoulay, D., Gornet, J.M., Lopes, G., Delvart, V., Samuel, D., Reynes, M., Bismuth, H. and Goldwasser, F. Primary Non-Hodgkin's Lymphomas of the Liver with Nodular Diffuse Infiltration Patterns Have Different Prognoses. Annals of Oncology 2001; 12: 1005-1010.
- 4. Ehsan, N., Badr, M.T., El-Refaie, A. and Attar, I.E. Diffuse Large B Cell Lymphoma of the Liver: Immunophenotypic Profile, Biological Properties and Association with Hepatitis C Virus Infection. *Nile Liver Journal* 2010; 1: 43-48.
- Resende, V., Oliveira, T.S., Gomes, R.T., Laboissiére, R.S., Tavares Jr., W.C. and Couto, O.F.M. (2013) Primary Hepatic Lymphoma: A Case Report. *International Journal of Surgery Case Reports* 2013; 4: 1165-1168.

- Barta SK, Xue X, Wang D, Tamari R, Lee JY, Mounier N, *et al.* Treatment factors affecting outcomes in HIVassociated non-Hodgkin lymphomas: a pooled analysis of 1546 patients. *Blood* 2013; 122(19): 3251-62.
- Zucca E, Roggero E, Bertoni F, Cavalli F. Primary extranodal non- Hodgkin's lymphomas. Part 1: Gastrointestinal, cutaneous and genitourinary lymphomas. Ann Oncol 1997; 8:727-37.
- 8. Bourhafour Mouna, Allam Wafae, M'rabti Hind, Errihani Hassan. Primary liver lymphoma: a case report and literature review *Journal of Cancer Therapy* 2011; 2: 725-727.
- 9. Nayer H, Weir EG, Sheth S, Ali SZ. Primary pancreatic lymphoma. Cancer 2004; 102: 315-21.
- 10. Fukita Y, Asaki T, Adachi S, Yasuda I, Toyomizu M, Katakura Y. Non- Hodgkin lymphoma mimicking pancreatic adenocarcinoma and peritoneal carcinomatosis. *J Clin Onco* 2013; 31: 373-376.

\*\*\*\*\*\*

### How to cite this article:

Jhutan Chowdhury and K Romeo Singh. 2016, Primary Non Hodgkins Lymphoma of Liver And Pancreas In An Aids Patient: A Case Report. *Int J Recent Sci Res.* 7(12), pp. 14858-14860.